A. ECG in rest



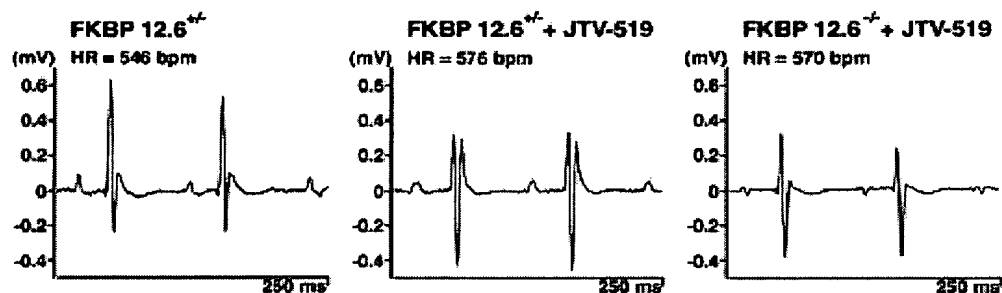

B. ECG following exercise + epinephrine



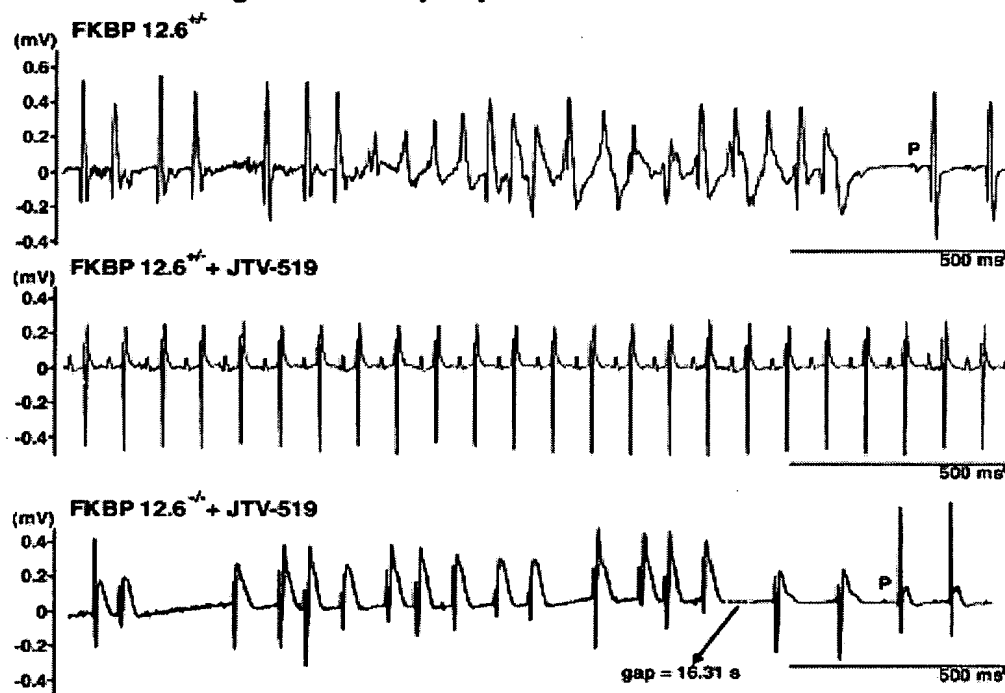

C. Sudden cardiac death



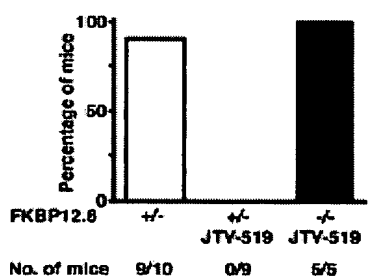

Sustained VT



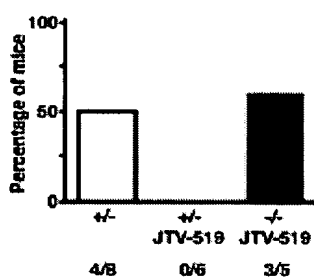

Non-sustained VT

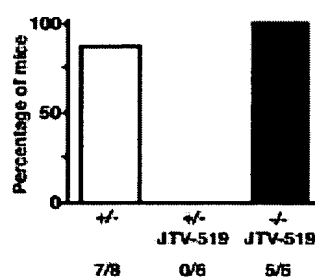

Fig. 1

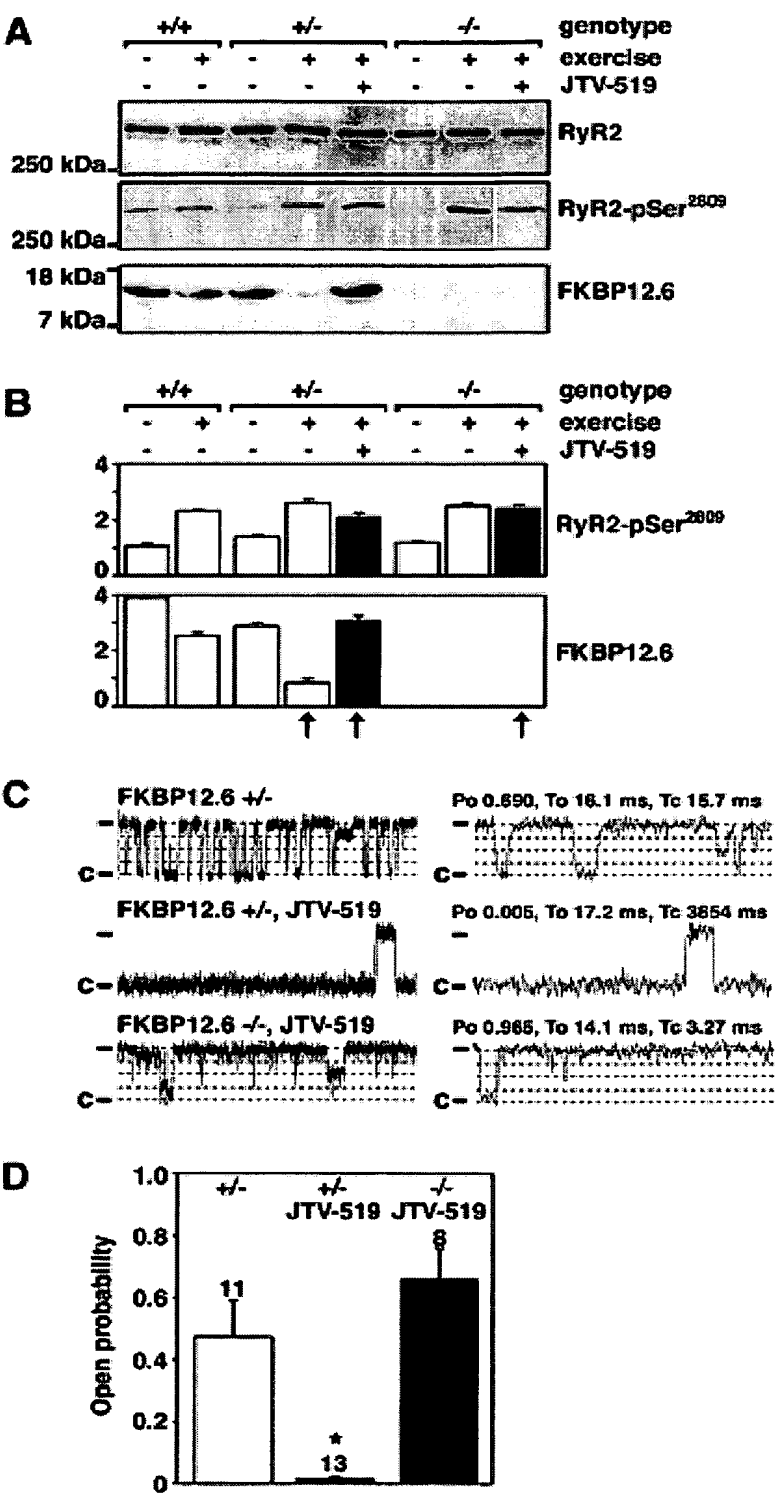

Fig. 2

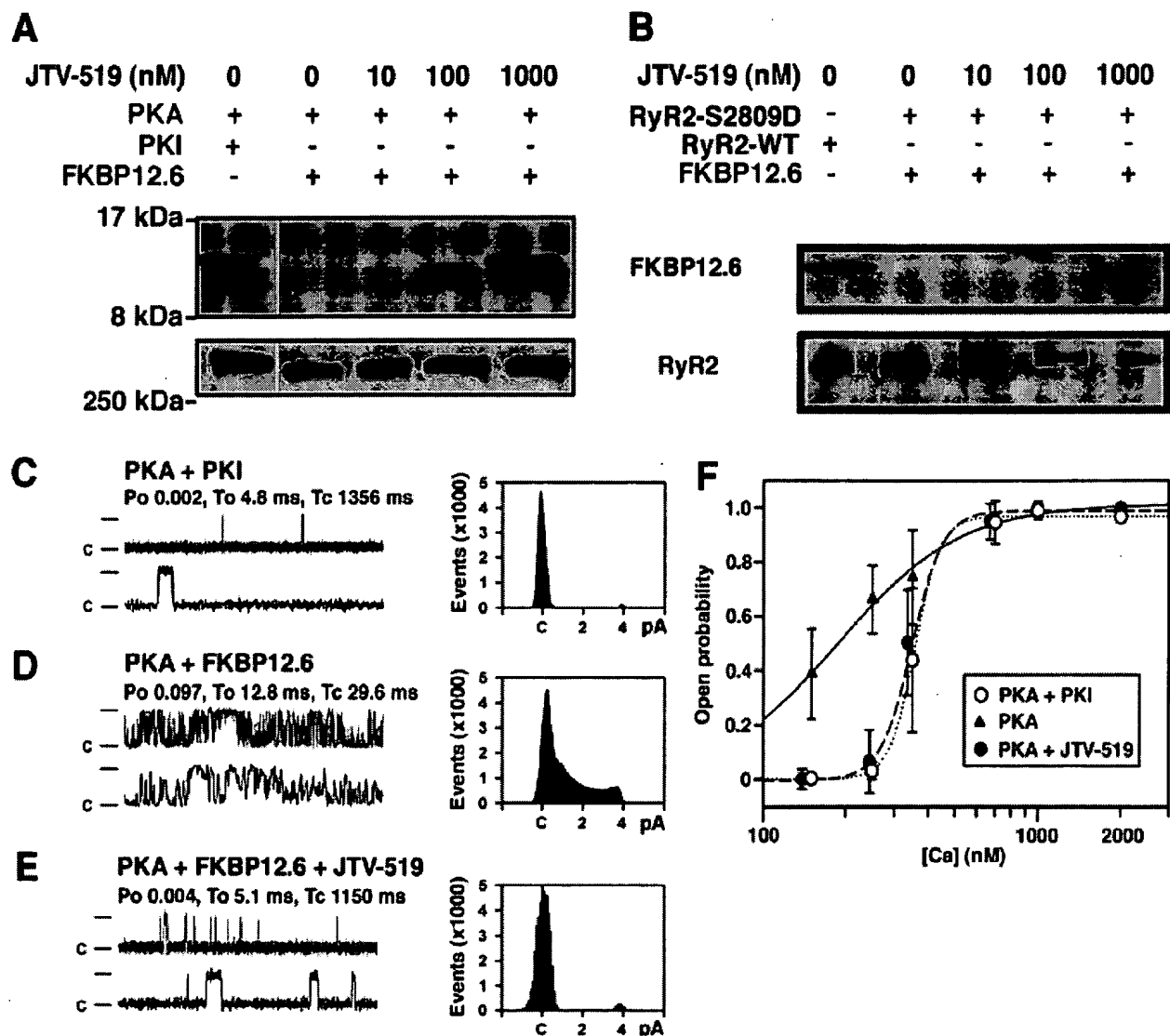

Fig. 3

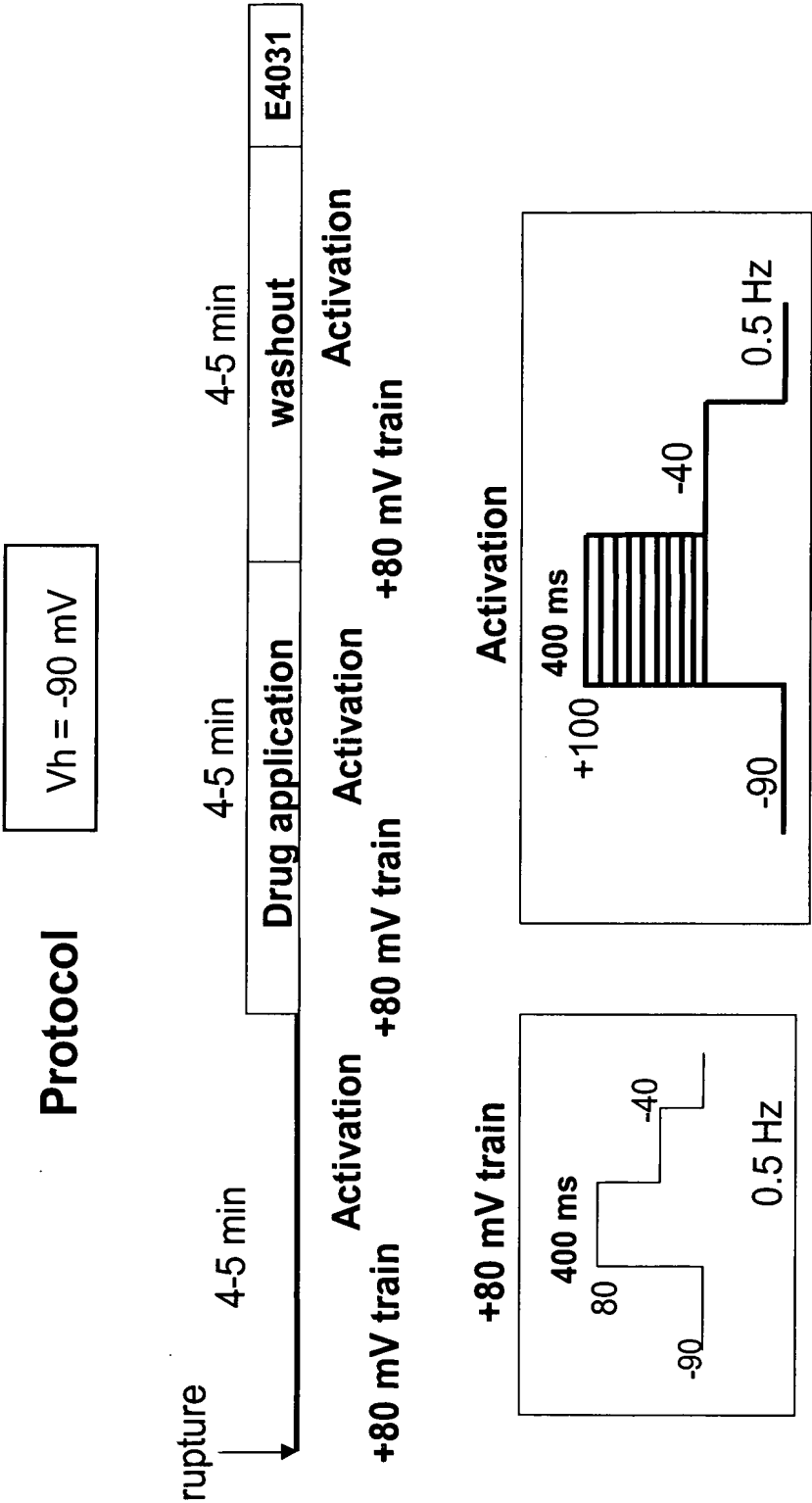

FIG. 4

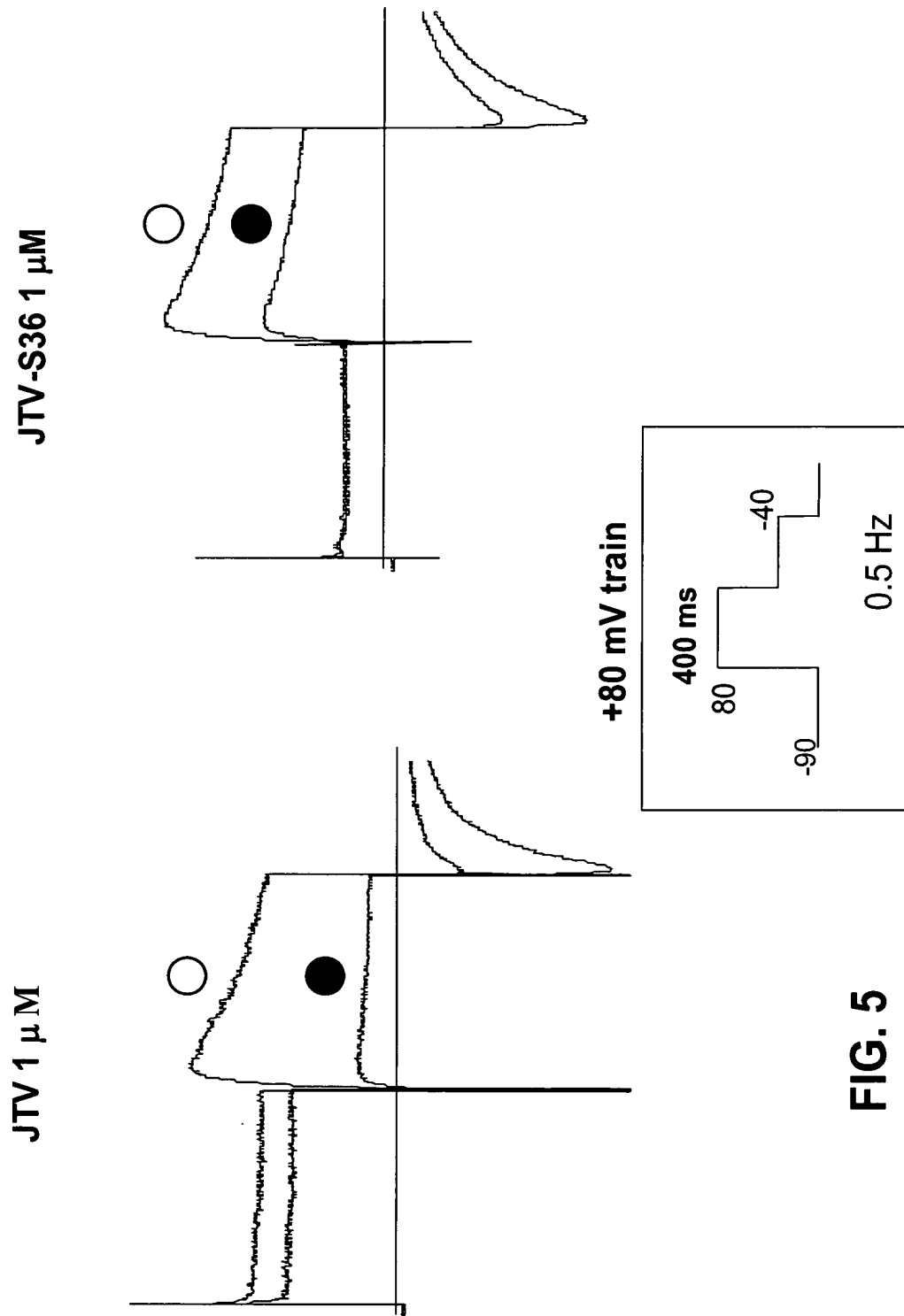

FIG. 5

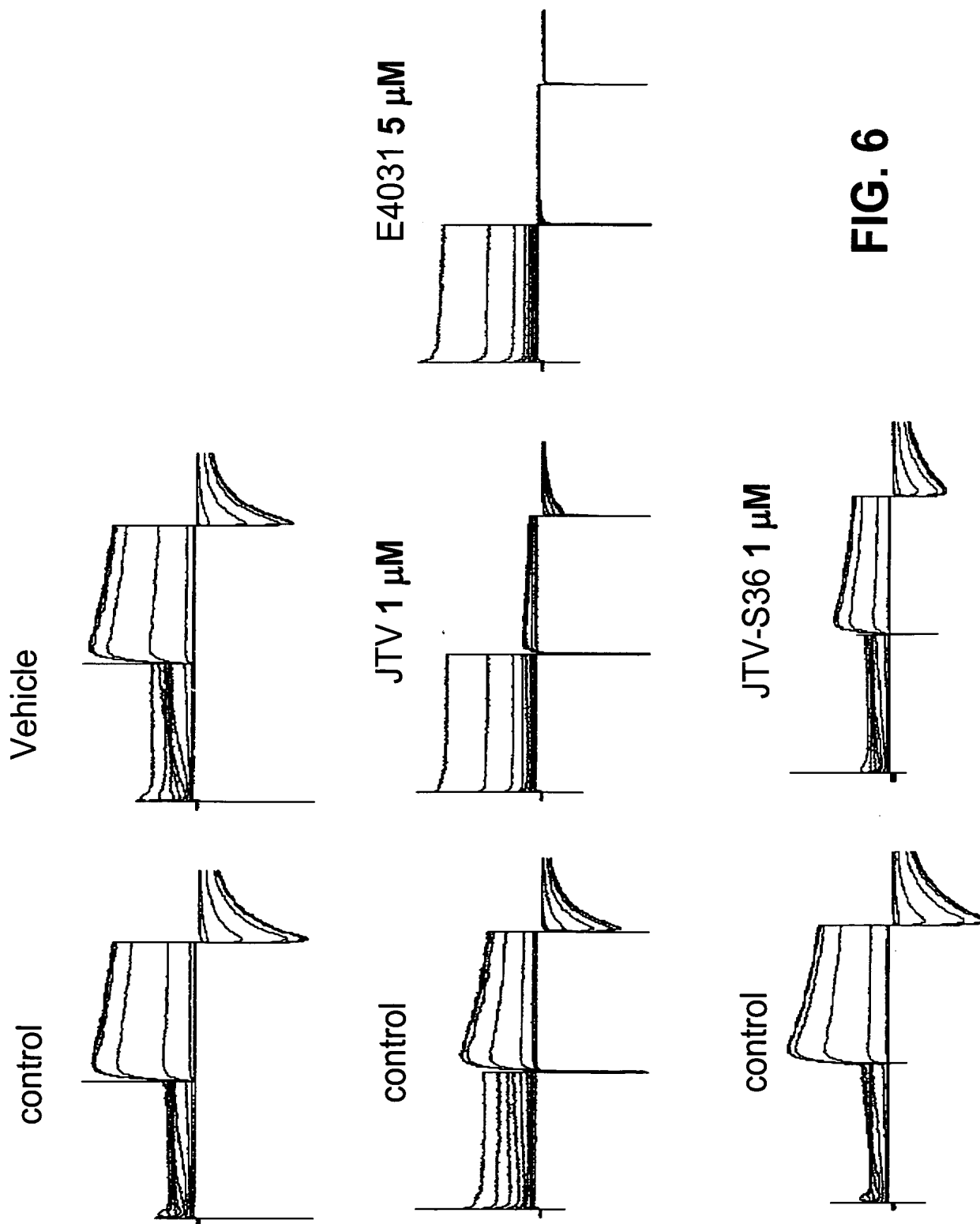

FIG. 6

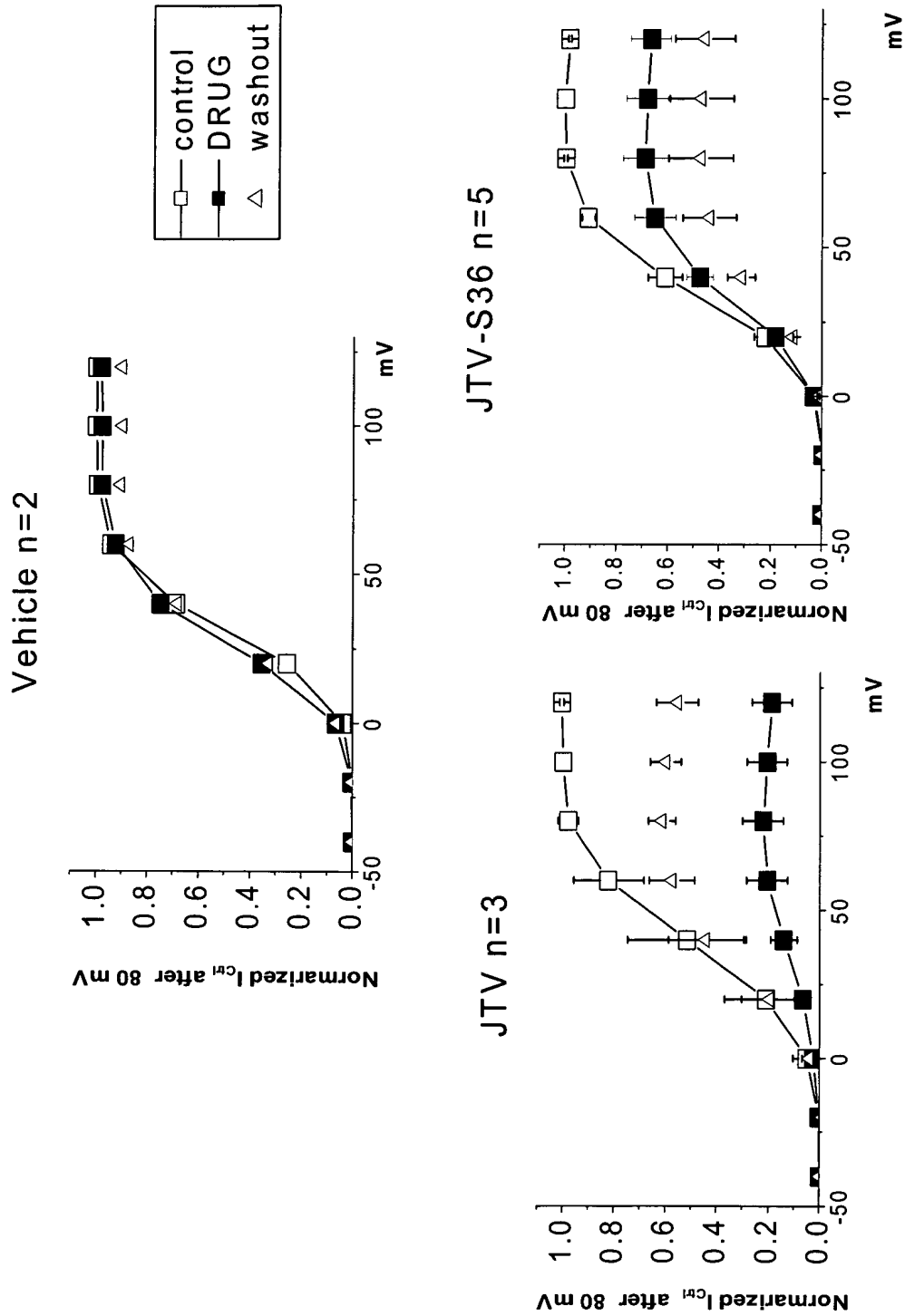

FIG. 7